Chest Radiology

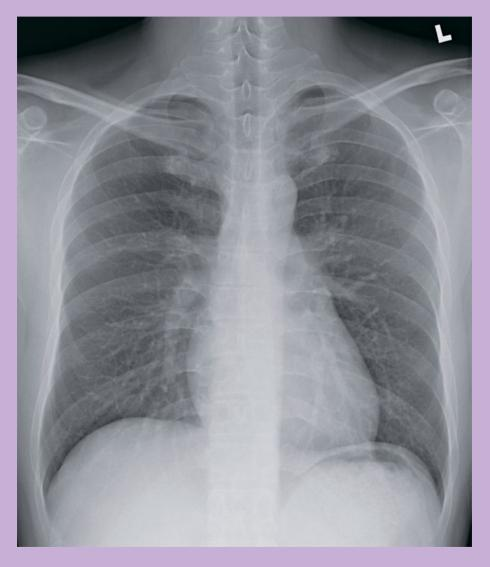



Hong Kong College of Radiologists

CH 1 Blunt chest trauma with suspected pulmonary injury

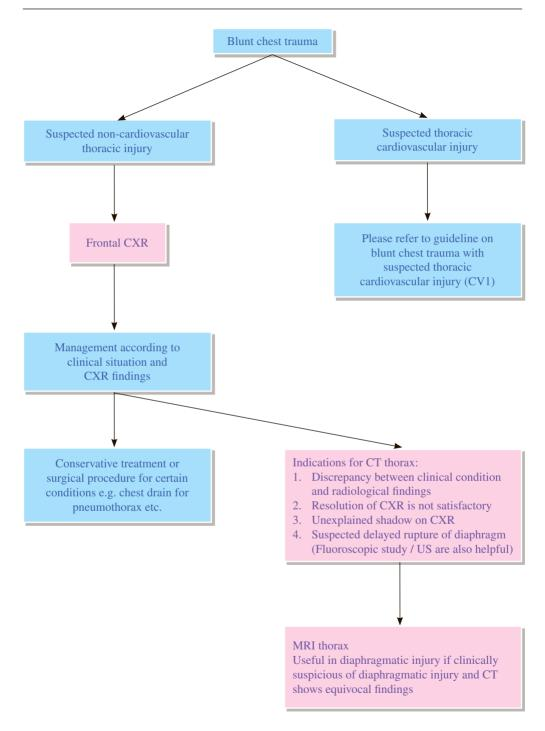

1 General

- 1.1 Clinical and radiological signs of significant lung injury are often absent on the initial evaluation. This is especially true for lung contusion for which the signs evolves over a period of 2 to 3 days.
- 1.2 There is no consistent relationship between evidence of external chest wall injury (either clinical or radiological signs) and the likelihood of serious underlying lung injury. This principle is especially important to remember when dealing with children, who because of their highly elastic chest walls can have serious lung injury even when there is no external sign of injury.
- **1.3** Radiographic studies greatly underestimate the true extent of lung and chest wall injury.

2 Plain radiograph

- 2.1 Chest X-ray (CXR) is the primary bedside imaging modality to evaluate the chest in post-traumatic patients.
- 2.2 CXR should preferably be taken in the erect posterior-anterior (PA) view. In case of major trauma, only supine anterior-posterior (AP) view may be possible.
- 2.3 Strict adherence to high standards of radiographic technique with respect to exposure factors, patient positioning and ventilation cycle is needed in order to obtain useful images.

3 CT

- 3.1 CT is the most sensitive and accurate imaging modality to evaluate the post-traumatic abdomen and chest.
- 3.2 CT is superior to CXR in imaging the chest wall, pulmonary parenchyma and mediastinum.
- 3.3 CT should be performed only if the patient's clinical condition is stable.

4 MRI

- 4.1 It is useful in assessing diaphragmatic integrity if there is clinical suspicion of diaphragmatic injury and CT shows equivocal findings.
- 4.2 MRI is most useful as a problem-solving tool and not as part of a standard trauma protocol, except in rare instances of significant thoracic spinal injury.

- 1. Chung JH, Cox CW, Mohammed TH, et al. ACR Appropriateness Criteria® Blunt Chest Trauma. Available at https://acsearch.acr.org/docs/3082590/Narrative/. American College of Radiology. Accessed 2017 April 19.
- Kaewlai R, Avery LL, Asrani AV, Novelline RA. Multidetector CT of Blunt Thoracic Trauma. Radiographics. 2008; 28: 1555-1570.
- 3. Zinck SE, Primack SL. Radiographic and CT Findings in Blunt Chest Trauma. J Thorac Imaging. 2000; 15: 87-96.

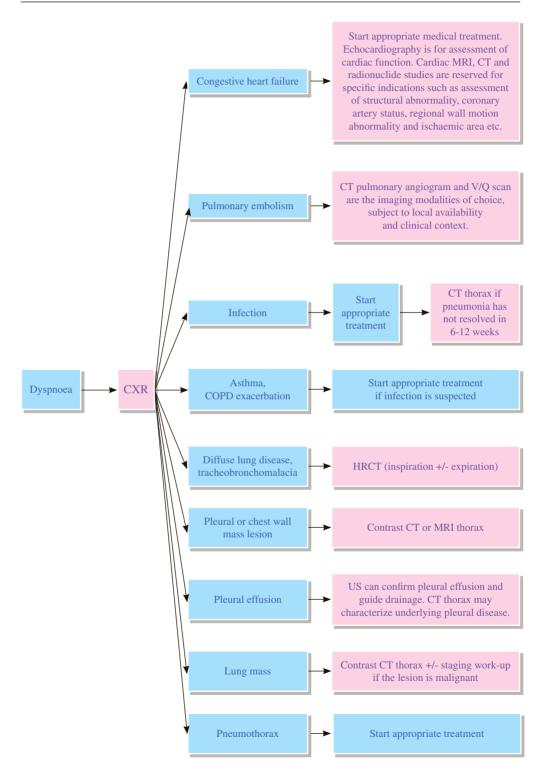

- 1 Dyspnoea can be broadly classified into cardiac or pulmonary origins.
- 2 Chest X-ray (CXR) usually forms part of the initial workup for patients presenting with dyspnoea.
- 3 In two-thirds of the cases, CXR can help to make a diagnosis.
- 4 For patients with asthma or chronic obstructive pulmonary disease (COPD) exacerbation, a CXR is only needed under specific circumstances, e.g. when infection is suspected or if the condition does not respond to treatment.
- 5 High resolution CT (HRCT) is useful for diffuse lung disease, for example, interstitial lung disease, bronchiectasis, pneumoconiosis, sarcoidosis and emphysema. Expiratory HRCT can detect air trapping and tracheobronchomalacia.
- 6 Contrast CT thorax is needed when there is persistent consolidation, suspicion of pulmonary embolism, pulmonary or extrapulmonary mass.
- 7 MRI is usually reserved for evaluation of pleural disease or patients with chest wall mass.

- Vogel-Claussen J, Elshafee ASM, Kirsch J, et al. ACR Appropriateness Criteria
 Bypere Suspected Cardiac Origin. Available at https://acsearch.acr.org/docs/69407/Narrative/. American College of Radiology. Accessed 2017 Jun 25.
- Dyer DS, Mohammed TH, Kirsch J, et al. ACR Appropriateness Criteria
 Chronic Dyspnea Suspected Pulmonary Origin. Available at https://acsearch.acr.org/docs/69448/Narrative/.

 American College of Radiology. Accessed 2017 Jun 25.
- Mukhopadhyay A, Lim TK. A prospective audit of referrals for breathlessness in patients hospitalized for other reasons. Singapore Med J. 2005; 46: 21-24.
- 4. The Royal College of Radiologists. iRefer: Making the best use of clinical radiology. 8th ed. London: The Royal College of Radiologists; 2017. Sections CC04, CC20, CC21, CC23, CC24, CC26.

CH 3 Acute chest pain with suspected pneumothorax

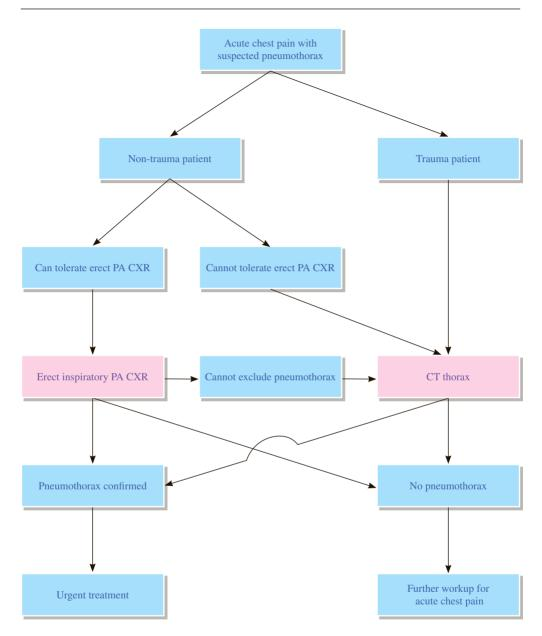

1 Plain radiograph

- 1.1 Posterior-anterior (PA) erect chest X-ray (CXR) in inspiration is recommended for the initial evaluation of suspected pneumothorax. In uncertain cases, such as in the presence of bullous lung disease, CT is preferred.
- 1.2 Lateral chest radiograph may provide additional information when a suspected pneumothorax is not confirmed on PA CXR but this is not routinely performed in everyday clinical practice.
- **1.3** Expiratory CXR is not thought to confer additional benefit in the routine assessment of pneumothorax.
- 1.4 Supine and lateral decubitus chest radiographs are mostly performed for trauma patients who cannot be safely positioned for erect PA view but these have been superseded by CT.

2 US

2.1 US only plays a subsidiary role in diagnosing pneumothorax and its efficacy highly depends on operator experience. US thus should not be a routine investigation.

3 CT

3.1 CT is the gold standard for detection of small pneumothoraces and for size estimation, and is recommended for uncertain or complex cases. It is also useful in detecting pneumothorax in the presence of bullous lung disease or surgical emphysema, and can also identify aberrant chest drain placement and other concomitant lung pathology.

- 1. MacDuff A, Arnold A, Harvey J; BTS Pleural Disease Guideline Group. Management of spontaneous pneumothorax: British Thoracic Society Pleural Disease Guideline 2010. Thorax. 2010; 65 Suppl 2: ii18-31.
- Glazer HS, Anderson DJ, Wilson BS, Molina PL, Sagel SS. Pneumothorax: appearances on lateral chest radiographs. Radiology. 1989; 173: 707–711.
- Zhang H, Liu ZH, Yang JX, Gan JX, Xu SW, You XD, et al. Rapid detection of pneumothorax by ultrasonography in patients with multiple trauma. Crit Care. 2006; 10: R112.
- Beres RA, Goodman LR. Pneumothorax: detection with upright versus decubitus radiography. Radiology. 1993; 186: 19–26.
- Kelly AM, Weldon D, Tsang AY, Graham CA. Comparison between two methods for estimating pneumothorax size from chest x-rays. Respir Med. 2006; 100: 1356–1359.

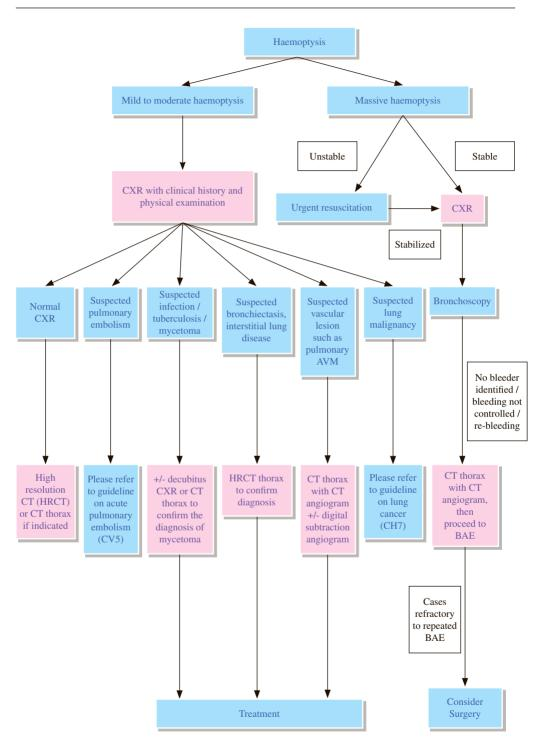

1 General

- 1.1 Haemoptysis is defined as the expectoration of blood that originates from the tracheobronchial tree or pulmonary parenchyma. The majority of cases are benign and are self-limiting episodes. However, its underlying aetiology must be evaluated. Common aetiologies include bronchitis, bronchiectasis, pneumonia, tuberculosis and malignancy.
- 1.2 The definition of massive haemoptysis varies in literature from 100 1000ml over 24 hours but the more widely used figure is expectoration of 300 600ml of blood over 24 hours. The source of bleeding is usually from erosion of systemic rather than pulmonary arteries. Notable exceptions are arteriovenous malformations (AVM) and pulmonary artery aneurysms. Bronchial artery embolization (BAE) has been shown to be an effective treatment to control massive haemoptysis. Most authors reserve surgery for cases refractory to repeated BAE.
- 1.3 The imaging modalities pertinent to the evaluation of non-massive haemoptysis include chest X-ray (CXR) and CT thorax.

2 Plain radiograph

2.1 CXR is efficacious in the initial evaluation.

3 CT and CT angiography

- 3.1 Contrast-enhanced CT is useful for localizing the bleeding site and diagnosing the underlying cause.
- 3.2 CT angiogram performed with MDCT allows non-invasive, rapid and detailed assessment of lung and thoracic vasculature. It is possible to delineate abnormal bronchial and non-bronchial arteries using a variety of reformatted images, which can serve as a roadmap to guide therapeutic embolization procedures. Hence, it should be performed prior to BAE if embolization is anticipated.

4 Angiography

- 4.1 Angiography is performed prior to treatment such as BAE, or for confirming the diagnosis and for the treatment of AVM.
- 4.2 BAE has been proven to be an effective treatment for massive and recurrent hemoptysis, either as first-line treatment or as an adjunct to elective surgery.

- NoëGD, JafféSM, MolanMP. CT and CT angiography in massive haemoptysis with emphasis on pre-embolization assessment. Clin Radiol. 2011; 66: 869-875.
- Chun JY, Morgan R, Belli AM. Radiological management of haemoptysis: A comprehensive review of diagnostic imaging and bronchial arterial embolization. Cardiovas Intervent Radiol. 2010; 33: 240-250.
- Haponil EF, Fein A, Chin R. Managing life-threatening haemoptysis: has anything really changed? Chest. 2000; 118: 1431-1435.
- 4. Khalil A, Fartoukh M, Tassart M, Parrot A, Marsault C, Carette MF. Role of MDCT in identification of the bleeding site and the vessels causing haemoptysis. AJR Am J Roentgenol. 2007; 188: W117-W125.
- Bruzzi JF, Remy-Jardin M, Delhaye D, Teisseire A, Khalil C, Remy J. Multi-detector row CT of haemoptysis. Radiographics. 2006; 26: 3-22.

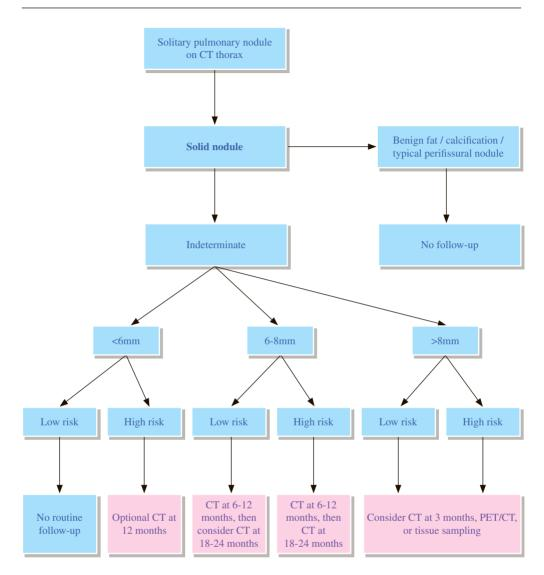

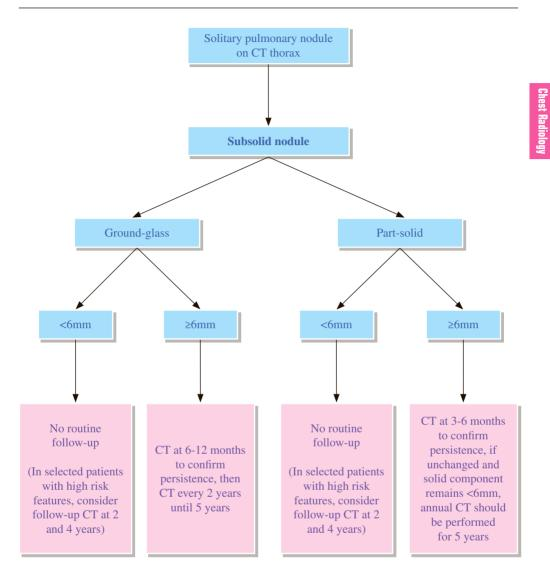

1 General

- 1.1 Solitary pulmonary nodule is defined as a relatively spherical opacity of which the diameter is 3cm or smaller. It is completely surrounded by lung with no associated atelectasis or hilar adenopathy detected.
- 1.2 These guidelines apply to incidental solitary lung nodule in patients aged 35 or above. They do not apply to patients with known primary cancer, immunosuppression or lung cancer screening.
- 1.3 The minimum threshold size for recommending follow-up is based on an estimated cancer risk in a nodule on the order of 1% or greater.
- 1.4 Estimation of an individual patient's risk of developing lung cancer is multi-factorial, including the size and morphology of lung nodule, history of smoking, exposure to other carcinogens, location of lung nodule, presence of emphysema and fibrosis, family history of lung cancer, ethnic background, age and gender etc. Different risk prediction models are available. In general, high risk factors include older age, heavy smoking, larger nodule size, irregular/spiculated margins, and upper lobe location.

2 CT

- 2.1 Thin section scans are needed to enable accurate characterization and measurement of small lung nodules.
- 2.2 Low-dose thin-slice unenhanced scans are recommended for follow-up of lung nodules.
- 2.3 Measurement of a lung nodule should be based on the average of its long- and shortaxis diameters, both of which should be obtained on the same transverse, coronal or sagittal reformatted images. The image which reveals the greatest diameter should be used. The measurement should be rounded to the nearest millimetre.
- 2.4 In practice, it is difficult to reliably define discrete solid components of part-solid nodules <6mm, therefore they are managed in a similar way that pure ground-glass lesions of equivalent size are treated.
- 2.5 Persistent part-solid nodules with solid component ≥6mm should be considered highly suspicious.
- 2.6 Contrary to growth in solid nodules which is based solely on size, in subsolid nodules, growth may manifest as an increase in size, an increase in attenuation, development of a solid component, or an increase in size of a solid component. In subsolid nodules, these imaging features of growth indicate an increased risk for malignancy.
- 2.7 Benign patterns of calcification in solitary lung nodules include dense central calcification, laminated calcification and diffuse calcification.
- 2.8 A typical perifissural nodule is attached to pulmonary fissure, homogenous, solid with smooth margin, and oval/lentiform/triangular in shape. Typical perifissural nodules are likely intrapulmonary lymph nodes.

- MacMahon H, Naidich DP, Goo JM, Lee KS, Leung ANC, Mayo JR, et al. Guidelines for Management of Incidental Pulmonary Nodules Detected on CT Images: From the Fleischner Society 2017. Radiology. 2017; 284: 228-243.
- Gould MK, Donington J, Lynch WR, Mazzone PJ, Midthun DE, Naidich DP, et al. Evaluation of Individuals With Pulmonary Nodules: When Is It Lung Cancer? Diagnosis and Management of Lung Cancer, 3rd ed: American College of Chest Physicians Evidence-Based Clinical Practice Guidelines. Chest. 2013; 143 (5 Suppl): e93Se120S.
- Truong MT, Ko JP, Rossi SE, Rossi I, Viswanathan C, Bruzzi JF, et al. Update in the Evaluation of Solitary Pulmonary Nodule. Radiographics. 2014; 34: 1658-1679.
- 4. de Hoop B, van Ginneken B, Gietema H, Prokop M. Pulmonary perifissural nodules on CT scans: Rapid growth is not a predictor of malignancy. Radiology. 2012; 265: 611-616.
- 5. Webb WR. Radiologic evaluation of the solitary pulmonary nodule. AJR Am J Roentgenol. 1990; 154: 701-708.

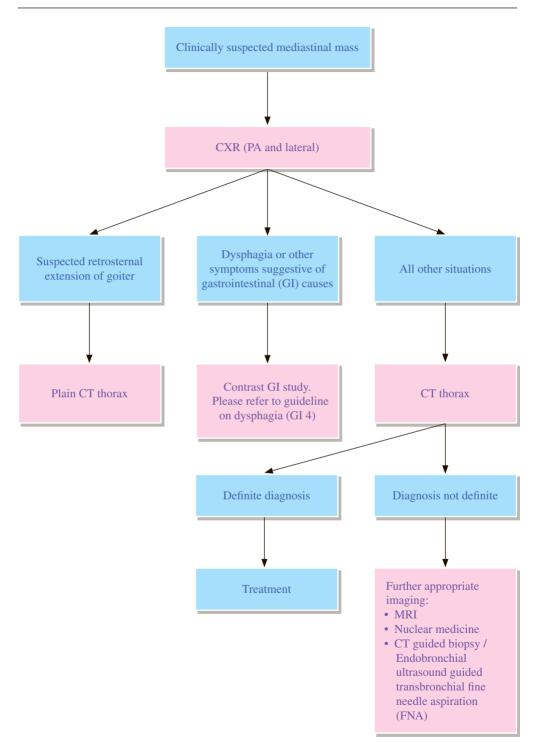

1 Plain radiograph

1.1 Posterior-anterior (PA) and lateral chest radiographs are appropriate initial investigations although the chest films are almost never specific.

2 Nuclear medicine

- 2.1 Choice of nuclear medicine imaging modality depends on clinical suspicion.
- 2.2 Fluorodeoxyglucose (FDG) PET/CT is useful in assessing the metabolic activity of the mediastinal mass, and helpful in characterizing the lesion. It guides subsequent invasive investigations and is helpful in staging malignancy. It is also useful in monitoring treatment response in various malignancies.
- 2.3 Technetium-99m (Tc-99m) pertechnetate thyroid scintigraphy is useful for confirming presence of thyroid tissue if retrosternal goiter is suspected.
- 2.4 FDG PET/CT, Gallium-67 scintigraphy and white blood cell scintigraphy are useful in characterizing an infective mass or abscess in mediastinum.

3 CT

- 3.1 CT is the most versatile and valuable imaging modality for confirming or excluding, localizing and characterizing a mediastinal mass.
- 3.2 CT is usually adequate for diagnosis and further studies are not necessary.
- 3.3 CT also examines the lungs, which is critically important in patients who may have a thoracic neoplasm.
- 3.4 CT is the gold-standard imaging modality for the pre-operative evaluation of patients with retrosternal goiter. CT is essential to define the extent and position of a retrosternal goiter. Iodinated contrast medium should be avoided because it would interfere with subsequent radionuclide imaging.
- 3.5 Often the mass has non-specific characteristics and requires biopsy for definitive diagnosis.

4 MRI

- 4.1 If CT defines a mass but subtle relationships of the mass to the spine and neural foramina need to be evaluated, or if chest wall invasion needs to be evaluated in more detail, MRI would be useful.
- 4.2 MRI is also an appropriate alternative for patients who cannot tolerate the iodinated contrast medium needed for CT, and for children and pregnant women who should avoid exposure to ionizing radiation.

- Grossmann Z, Katz D, Alberico R, Loud P. Cost-effective diagnostic imaging the clinician's guide. 4th ed. Mosby 2006. p. 156-163.
- Qureishi A, Garas G, Tolley N, Palazzo F, Athanasiou T, Zacharakiz E. Can pre-operative computed tomography predict the need for a thoracic approach for removal of retrosternal goitre? Int J Surg. 2013; 11: 203–208.
- Jr. Ray CE, English B, Funaki BS, Burke CT, Fidelman N, Ginsburg ME, et al. ACR appropriateness criteria® radiologic management of thoracic nodules and masses. J Am Coll Radiol. 2012; 9: 13-19.
- 4. Department of Health, Government of Western Australia. Diagnostic Imaging Pathways Mediastinal Mass (Suspected). Perth: Department of Health, Government of Western Australia; 2012 January.
- Yasufuku K, Nakajima T, Fujiwara T, Yoshino I, Keshavjee S. Utility of endobronchial ultrasound-guided transbronchial needle aspiration in the diagnosis of mediastinal masses of unknown etiology. Ann Thorac Surg. 2011; 91: 831-836.

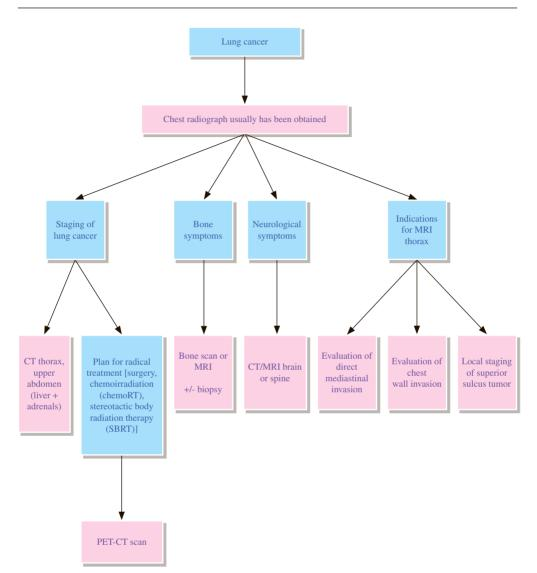

1 Plain radiograph

- 1.1 Many primary lung cancers are initially detected on chest radiograph.
- 1.2 In certain instances, the chest radiograph alone is sufficient for staging, e.g. when an obvious metastatic bone lesion is detected or when large bulky contralateral mediastinal lymph nodes are present.
- 1.3 Chest X-ray (CXR) can be used to monitor treatment response if CT is not available.

2 CT

- 2.1 CT is the main imaging modality of choice for evaluating patients with bronchogenic carcinoma.
- 2.2 CT has limitations in staging since there are no morphologic criteria to distinguish between benign and malignant lymph nodes, with low sensitivity and specificity in detecting nodal metastasis.
- 2.3 CT should include the adrenal glands.
- 2.4 CT has limited value in detecting chest wall and mediastinal invasion.

3 Fluorodeoxyglucose (FDG) PET-CT

- 3.1 Whole body FDG PET-CT is the preferred imaging modality for staging of non-small cell lung cancer in patients who are planned to be treated with curative intent.
- 3.2 FDG PET-CT has better sensitivity and specificity than CT alone in identification of nodal metastases with an overall sensitivity of 80–90% and specificity of 85–95%.
- 3.3 FDG PET-CT detects ~24% occult extrathoracic metastases in patients who are initially planned to undergo curative resection.
- 3.4 It decreases the number of futile thoracotomy by an additional 21%.
- 3.5 FDG PET-CT is an excellent tool for monitoring of treatment response.

4 Bone scan

- 4.1 Bone scintigraphy has high sensitivity (93.3%) for detecting osseous metastases.
- 4.2 Routine bone scintigraphy is not warranted, and is only reserved for symptomatic patients or those with biochemical abnormalities.
- 4.3 If whole body FDG PET has already been performed, additional bone scintigraphy is not necessary in most circumstances.

5 MRI

- 5.1 MRI is particularly useful in determining certain parameters of unresectability for superior sulcus cancer such as invasion into vertebral body, spinal canal, neural foramina, subclavian artery or brachial plexus.
- 5.2 MRI is useful in assessing chest wall and mediastinal invasion.
- 5.3 Using Cine MRI during free breathing, presence of sliding between the tumor and mediastinum or chest wall has been shown to be diagnostic of lack of invasion; the converse however may not necessarily indicate invasion since adhesion from local inflammatory changes may also restrict tumour motion.

- Ravenel JG, Mohammed TH, Rosenzweig KE, et al. ACR Appropriateness Criteria[®] Non-invasive Clinical Staging of Bronchogenic Carcinoma. Available at https://acsearch.acr.org/docs/69456/Narrative/. American College of Radiology. Accessed 2017 June 6.
- 2. Patz EF. Imaging bronchogenic carcinoma. Chest. 2000; 117: 90S-95S.
- Higashino T, Ohno Y, Takenaka D, Watanabe H, Nogami M, Ohnayashi C. Thin-section multiplanar reformats from multidetector-row CT data:utility for assessment of regional tumor extent in non-small cell lung cancer. Eur J Radiol. 2005; 56: 48-55.
- Bruzzi JF, Komaki R, Walsh GL, Truong MT, Gladish GW, Monden RF, et al.Imaging of non-small cell lung cancer of the superior sulcus: part 2: Initial staging and assessment of resectability and therapeutic response. Radiographics. 2008; 28: 561-572.
- National Institute for Health and Clinical Excellence (2011) Lung cancer: diagnosis and management. NICE guideline (CG121).
- De Leyn P, Dooms C, Kuzdzal J, Lardinois D, Passlick B, Rami-Porta R, et al. Revised ESTS guidelines for preoperative mediastinal lymph node staging for non-small-cell lung cancer. Eur J Cardiothorac Surg. 2014; 45: 787-798.
- Darling GE, Maziak DE, Inculet RI, Gulenchyn KY, Driedger AA, Ung YC, et al. Positron emission tomographycomputed tomography compared with invasive mediastinal staging in non-small cell lung cancer: results of mediastinal staging in the early lung positron emission tomography trial. J Thorac Oncol. 2011; 6: 1367-1372.
- Macmanus MP, Hicks RJ, Matthews JP, Hogg A, McKenzie AF, Wirth A, et al. High rate of detection of unsuspected distant metastases by PET in apparent stage III non-small-cell lung cancer: implications for radical radiation therapy. Int J Radiat Oncol Biol Phys. 2001; 50: 287-293.
- 9. Spira A, Ettinger DS. Multidisciplinary Management of Lung Cancer. N Engl J Med. 2004; 350: 379-392.
- vanTinteren H, Hoekstra OS, Smit EF, van den Bergh JH, Schreurs AJ, Stallaert RA, et al. Effectiveness of positron emission tomography in the preoperative assessment of patients with suspected non-small-cell lung cancer: the PLUS multicentre randomised trial. Lancet. 2002; 359: 1388-1393.
- Pottgen C, Levegrun S, Theegarten D, Marnitz S, Grehl S, Pink R, et al. Value of 18F-fluoro-2-deoxy-D-glucosepositron emission tomography/computed tomography in non-small-cell lung cancer for prediction of pathologic response and times to relapse after neoadjuvant chemoradiotherapy. Clin Cancer Res. 2006; 12: 97-106.
- Min JW, Um SW, Yim JJ, Yoo CG, Han SK, Shim YS, et al. The Role of Whole-Body FDG PET/CT, Tc 99m MDP Bone Scintigraphy, and Serum Alkaline Phosphatase in Detecting Bone Metastasis in Patients with Newly Diagnosed Lung Cancer. J Korean Med Sci. 2009; 24: 275-280.